Patient 1:



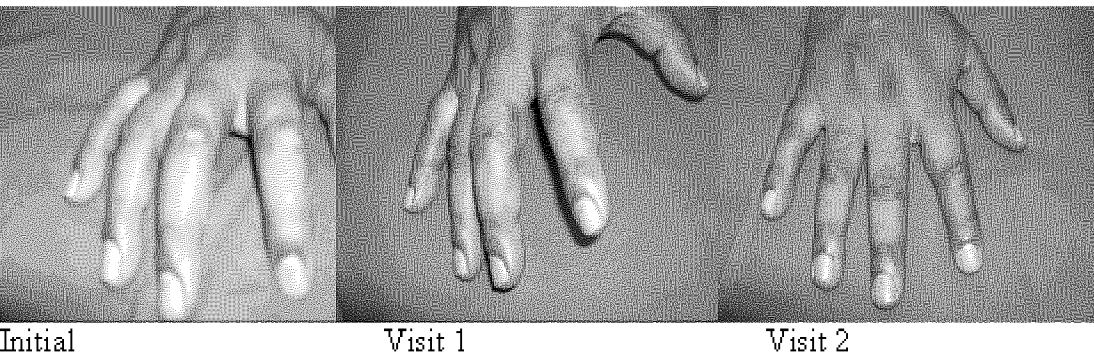

Patient 2:

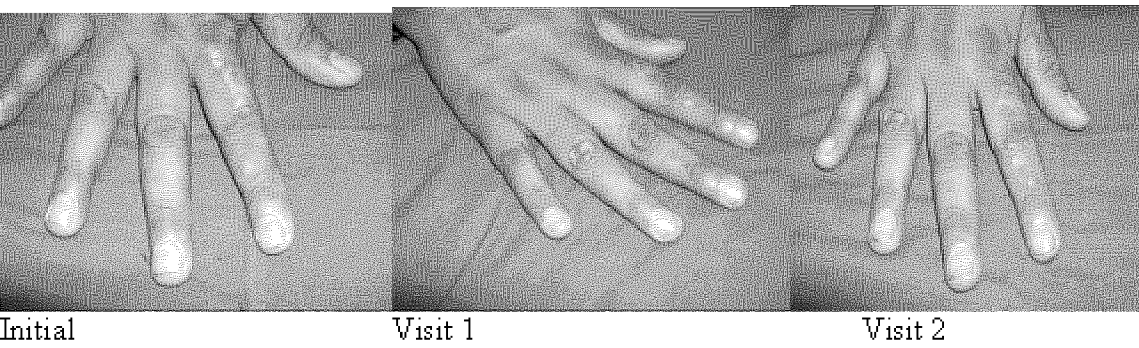

Patient 3



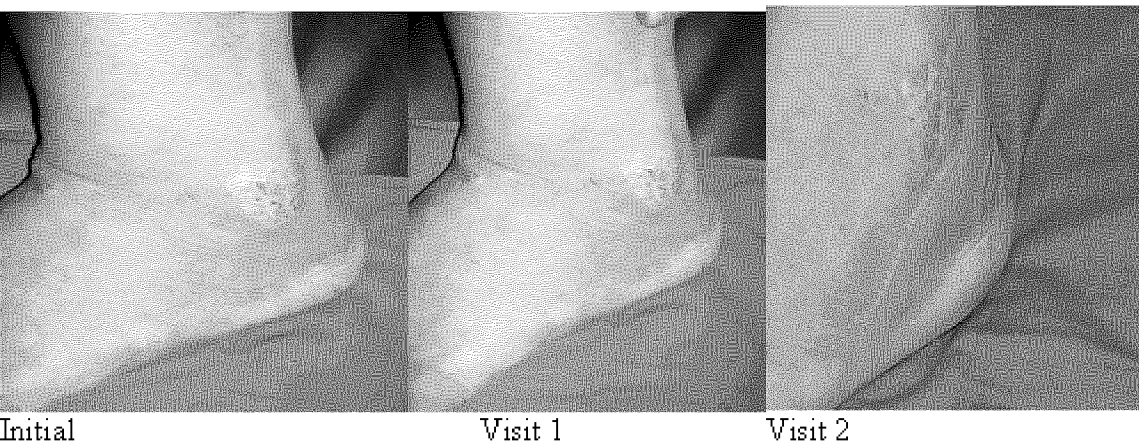

**Figure 1: Improvement in psoriasis lesions –Patient 1, Patient 2, Patient 3.  
Photographs show initial lesion and lesion appearance at 4 week intervals**

Patient 4



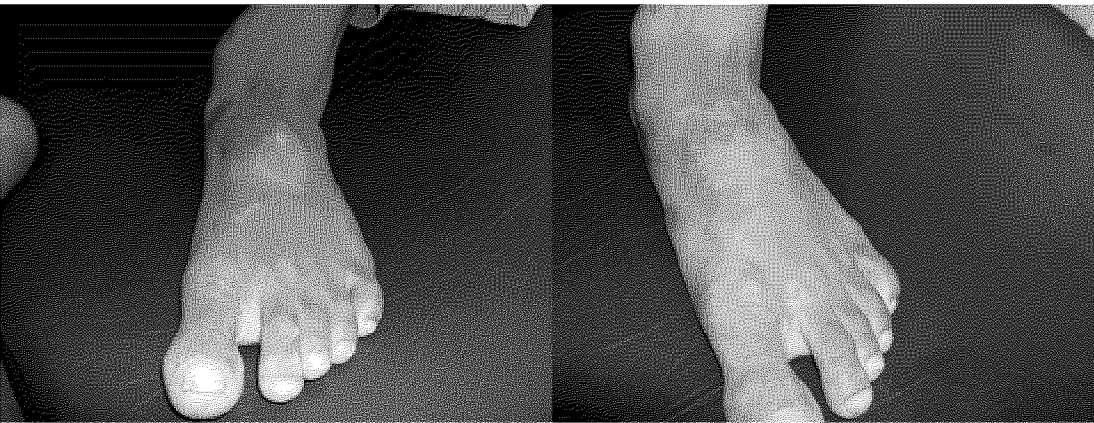

Initial

Final visit

Patient 5



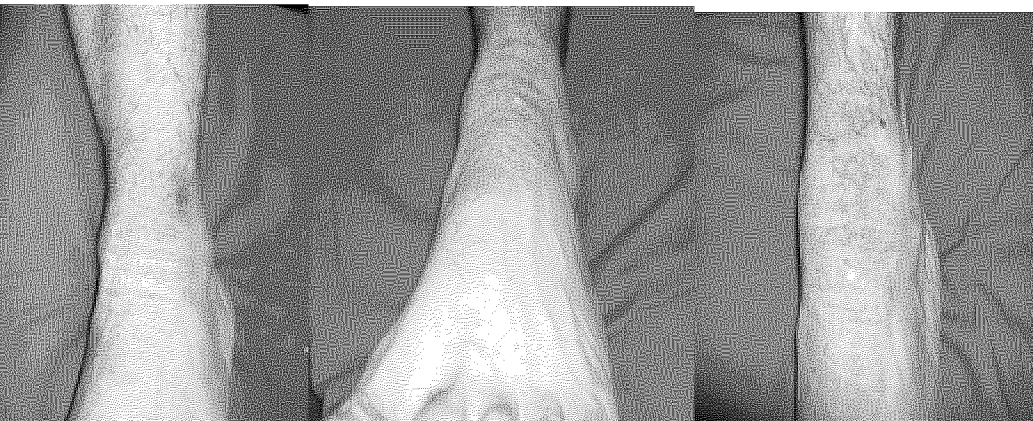

Initial

Visit 1

Visit 2

Patient 6



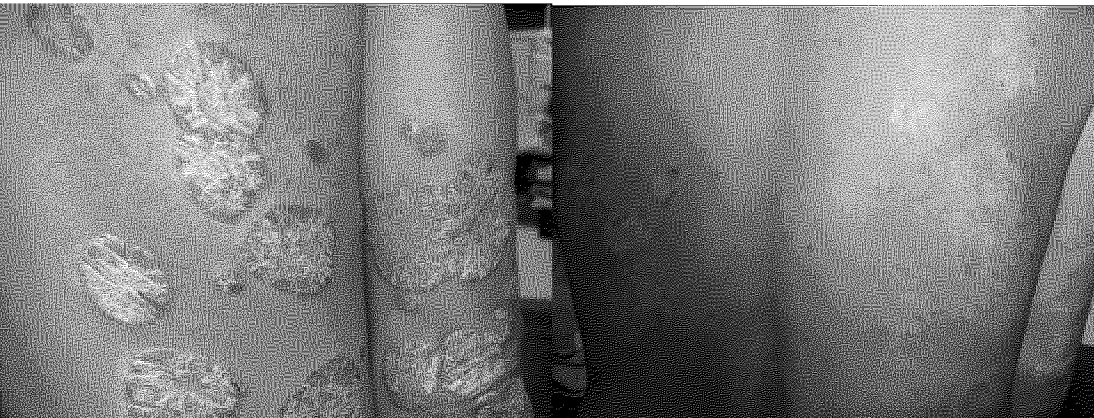

Initial

Visit 2

**Figure 2: Improvement in psoriasis lesions –Patient 4, Patient 5, Patient 6. Photographs show initial lesion and lesion appearance at 4 week intervals**

Patient 7



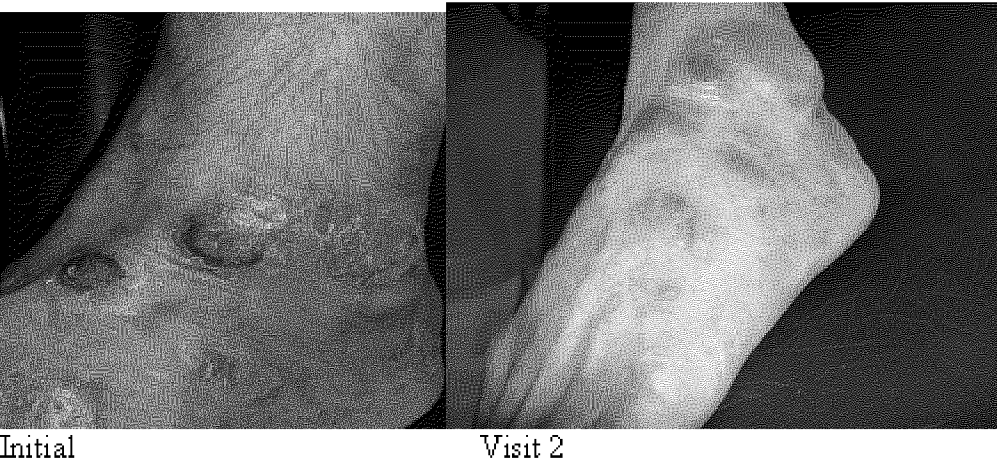

Patient 8



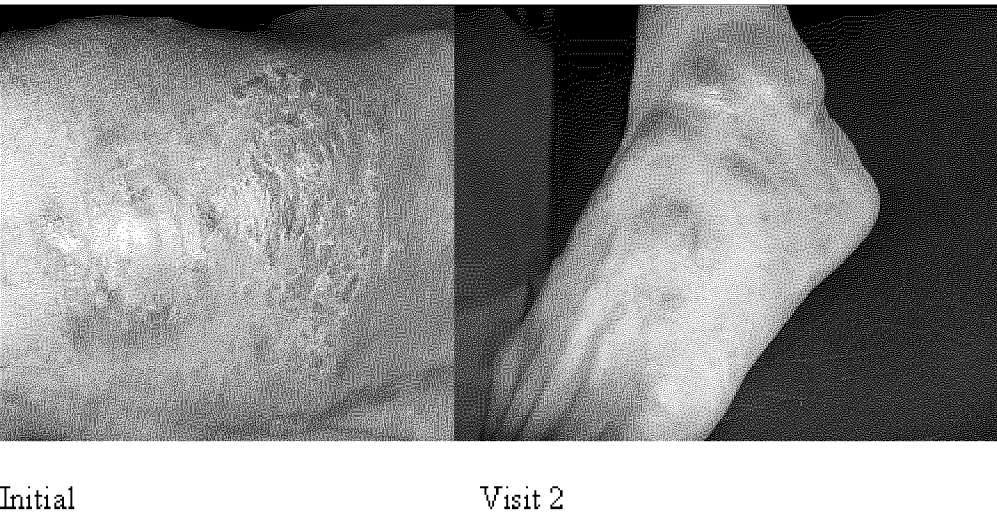

Patient 9



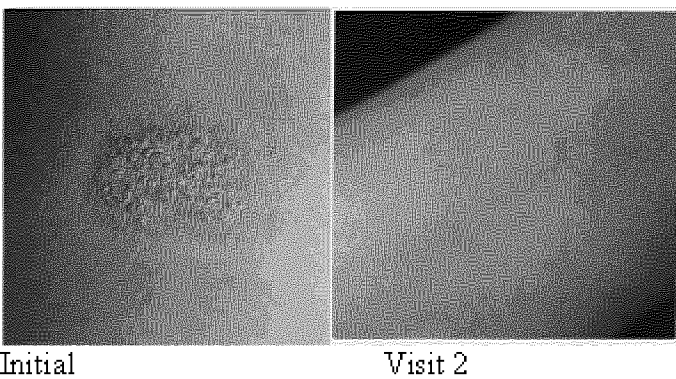

**Figure 3: Improvement in psoriasis lesions –Patient 7, Patient 8, Patient 9. Photographs show initial lesion and lesion appearance at 4 week intervals**



Patient 10



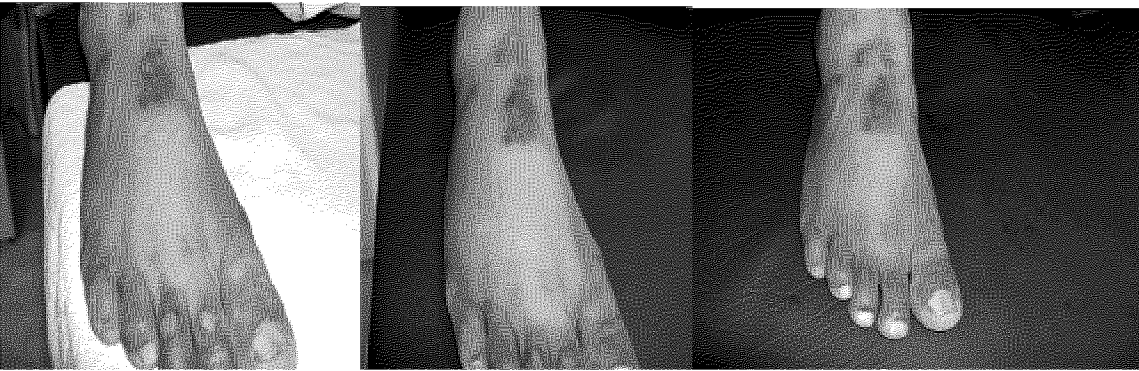

Patient 11



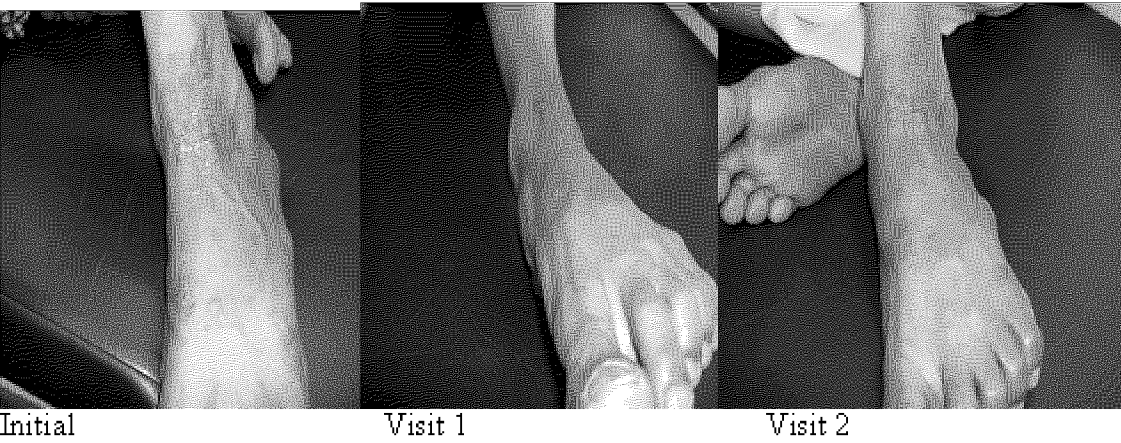

Patient 12



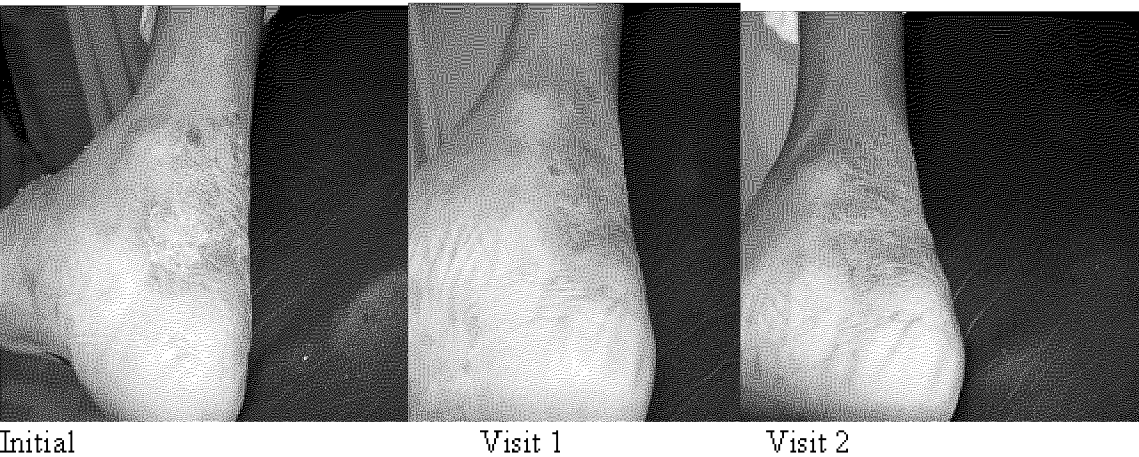

**Figure 4: Improvement in psoriasis lesions –Patient 10, Patient 11, Patient 12.  
Photographs show initial lesion and lesion appearance at 4 week intervals**